MARRI MOHAN RAO

19/09/2020 17:07:47

53 Years

Male

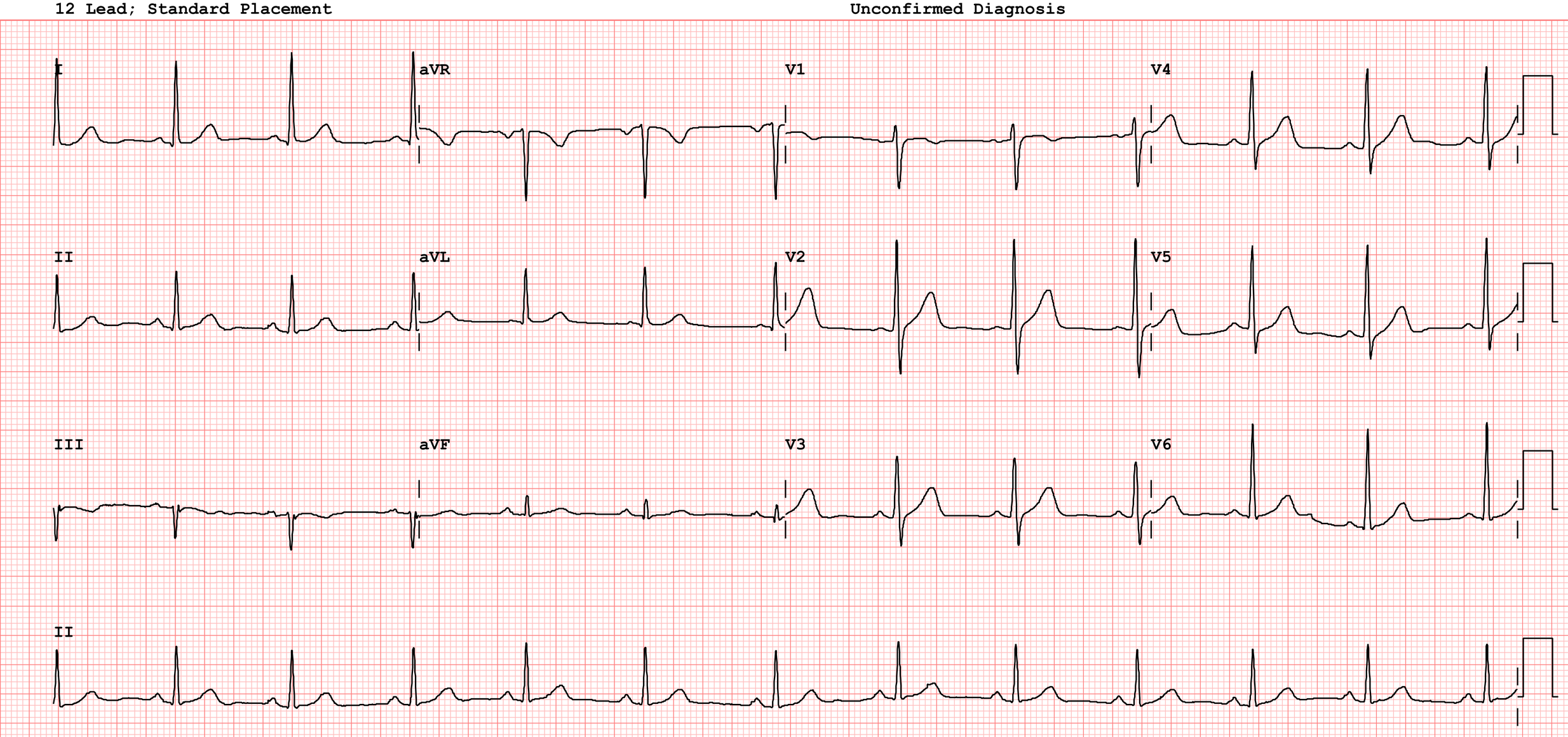
SRINIVASA HEART CENTRE,HNK,WGL.

Rate	74	. SINUS RHYTHM	normal P axis, V-rate 50- 99
RR	811	. ABNORMAL R-WAVE PROGRESSION, EARLY TRANSITION	QRS area>0 in V2
PR	141	. BASELINE WANDER IN LEAD(S) V1	
QRSD	88		
QT	361		
QTcB	401		
QTcF	387		
--AXIS--			
P	49		
QRS	9		
T	18		

- OTHERWISE NORMAL ECG -

12 Lead; Standard Placement

Unconfirmed Diagnosis



Device:

Speed: 25 mm/sec

Limb: 10 mm/mV

Chest: 10.0 mm/mV

F 60~ 0.15-150 Hz

100B CL

P?